## **EAS Journal of Radiology and Imaging Technology**

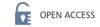

Abbreviated Key Title: EAS J Radiol Imaging Technol ISSN: 2663-1008 (Print) & ISSN: 2663-7340 (Online) Published By East African Scholars Publisher, Kenya

Volume-3 | Issue-5 | Sept-Oct-2021 |

DOI: 10.36349/easjrit.2021.v03i05.012

#### Original Research Article

# To Determine the Incidence of Typical and Atypical Regions of Parenchymal Involvement in Posterior Reversible Encephalopathy Syndrome

Dr. M. Kalaichezhian Mariappan<sup>1\*</sup>

<sup>1</sup>MD., Associate Professor, Department of Radiology and Imaging Sciences, Sree Balaji Medical College and Hospital, 7, CLC Works Rd, Shankar Nagar, Chromepet, Chennai, Tamil Nadu 600044, India

#### **Article History**

Received: 29.08.2021 Accepted: 06.10.2021 Published: 10.10.2021

Journal homepage: <a href="https://www.easpublisher.com">https://www.easpublisher.com</a>



Abstract: Posterior reversible encephalopathy syndrome (PRES) is a clinical and radiological entity of acute neurological symptoms associated with characteristic MRI findings, characterized by bilateral symmetrical parietooccipital vasogenic edema but may occur in other lobes also. We aim to determine the incidence of typical and atypical regions of involvement in posterior reversible encephalopathy syndrome. Retrospective Study was carried out in the Department of Radiology, Sree Balaji Medical College and Hospital, Chennai, for a period of 8 years, from 2013 to April 2021. A total of 24 patients with MRI findings of PRES were studied and classified according to the incidence of Typical and atypical regions of involvement

Key words: PRES, MRI, T2, FLAIR, Vasogenic edema.

Copyright © 2021 The Author(s): This is an open-access article distributed under the terms of the Creative Commons Attribution 4.0 International License (CC BY-NC 4.0) which permits unrestricted use, distribution, and reproduction in any medium for non-commercial use provided the original author and source are credited.

#### Introduction

Posterior reversible encephalopathy syndrome (PRES) is a clinical and radiological entity of acute neurological symptoms associated with characteristic MRI finding. Vasogenic edema in the grey and white matter of parieto - occipital regions is the classical MRI findings [1]. Though more widely recognized, controversy still exists as to the mechanism responsible for the brain edema, the most likely understood explanation is disruption of the cerebral vascular autoregulation and endothelial dysfunction leading to vasogenic edema [3-6]. MR imaging is considered the gold standard imaging modality, and is recommended to be performed as soon as PRES is suspected [11]. The typical imaging findings of PRES are most apparent as hyperintensity on FLAIR images in the parietooccipital and posterior frontal cortical and subcortical white matter regions; less commonly, the brainstem, basal

ganglia, and cerebellum are involved [1, 2, 7-10]. Atypical imaging appearances include contrast enhancement, hemorrhage, and restricted diffusion on MRI.

#### MATERIALS AND METHODS

The Study was conducted from 2013 to April 2021 for a period of 8 years in the Department Of Radiology, Sree Balaji Medical College and Hospital, Chennai. A total of 24 patients with MRI findings of PRES were studied and classified according to the incidence of atypical and typical regions of involvement. The MRI examinations were performed on Hitachi 1.5 tesla and GE 3 Tesla machines. However, the standard protocol included, unenhanced axial FLAIR, T1-weighted, and T2-weighted images in all 24 cases eventually confirmed as PRES.

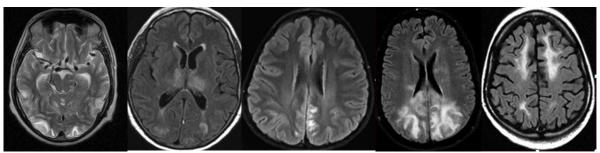

Figure-1: A: Parieto- Occipital, B: Thalamus, C: Parietal, D: Parieto - Occipital, E: Frontal

## RESULTS AND STATISTICAL ANALYSIS

A total of 24 patients were analysed with MRI findings of PRES. Age group included between 16–70 years. Location of vasogenic edema were tabulated and calculated using standard Microsoft statistical package. The regions of brain mostly involved (Figure A-E).

	Parietooccipital (n = 22, 91.6%)
_	Frontal (n = 18, 75.0%)
	Temporal $(n = 16, 66.6\%)$
_	Cerebellum (n = $8, 33.3\%$ )
_	Thalamus $(n = 5, 20.8\%)$
	Brainstem (n = $4, 16.6\%$ )
	Basal ganglia (n = 2, 8.3 %)

### **DISCUSSION**

The purpose of this study is to analyse both the typical and atypical regions of involvement of PRES. In our study vasogenic edema was present more commonly in parietooccipital, frontal and temporal regions. Less commonly in thalamus, brainstem and basal ganglia (Figure 1). PRES is not entirely an posterior phenomenon but can be in other regions also. A thorough knowledge about the Atypical regions of PRES is needed for further management and follow up imaging whenever necessary. Although CT scan in acute situations may help to rule out hemorrhage and ischemia, it may not always diagnose PRES [2].

#### REFERENCES

- Hinchey, J., Chaves, C., Appignani, B., Breen, J., Pao, L., Wang, A., ... & Caplan, L. R. (1996). A reversible posterior leukoencephalopathy syndrome. *New England Journal of Medicine*, 334(8), 494-500.
- Schwartz, R. 1., Jones, K. M., Kalina, P., Bajakian, R. L., Mantello, M. T., Garada, B., & Holman, B. L. (1992). Hypertensive encephalopathy: findings on CT,

- MR imaging, and SPECT imaging in 14 cases. *AJR. American journal of roentgenology*, 159(2), 379-383.
- Schwartz, R. B., Bravo, S. M., Klufas, R. A., Hsu, L. I. A. N. G. G. E., Barnes, P. D., Robson, C. D., & Antin, J. H. (1995). Cyclosporine neurotoxicity and its relationship to hypertensive encephalopathy: CT and MR findings in 16 cases. AJR. American journal of roentgenology, 165(3), 627-631.
- Schwartz, R. B., Feske, S. K., Polak, J. F., DeGirolami, U., Iaia, A., Beckner, K. M., ... & Repke, J. T. (2000). Preeclampsia-eclampsia: clinical and neuroradiographic correlates and insights into the pathogenesis of hypertensive encephalopathy. *Radiology*, 217(2), 371-376.
- Truwit, C. L., Denaro, C. P., Lake, J. R., & DeMarco, T. (1991). MR imaging of reversible cyclosporin Ainduced neurotoxicity. *American journal of neuroradiology*, 12(4), 651-659.
- Covarrubias, D. J., Luetmer, P. H., & Campeau, N. G. (2002). Posterior reversible encephalopathy syndrome: prognostic utility of quantitative diffusionweighted MR images. American Journal of Neuroradiology, 23(6), 1038-1048.
- 7. Schwartz, R. B., Mulkern, R. V., Gudbjartsson, H., & Jolesz, F. (1998). Diffusion-weighted MR imaging in hypertensive encephalopathy: clues to pathogenesis. *American journal of neuroradiology*, 19(5), 859-862.
- 8. Dillon, W. P., & Rowley, H. O. W. A. R. D. (1998). The reversible posterior cerebral edema syndrome. *American journal of neuroradiology*, *19*(3), 591-591.
- 9. Johansson, B. B. (1984). The blood-brain barrier and cerebral blood flow in acute hypertension. *Acta Medica Scandinavica*, 215(S678), 107-112.
- Tamaki, K. I. N. Y. A., Sadoshima, S. E. I. Z. O., Baumbach, G. L., Iadecola, C. O. N. S. T. A. N. T. I. N. O., Reis, D. J., & Heistad, D. D. (1984). Evidence that disruption of the blood-brain barrier precedes reduction in cerebral blood flow in hypertensive encephalopathy. *Hypertension*, 6(2\_pt\_2), I-75-I-81.
- Roth, C., & Ferbert, A. (2011). The posterior reversible encephalopathy syndrome: what's certain, what's new?. *Practical neurology*, 11(3), 136-144.

**Cite This Article:** M. Kalaichezhian Mariappan (2021). To Determine the Incidence of Typical and Atypical Regions of Parenchymal Involvement in Posterior Reversible Encephalopathy Syndrome. *EAS J Radiol Imaging Technol*, *3*(5), 275-276.