#### **Cross Current International Journal of Medical and Biosciences**

Abbreviated Key Title: Cross Current Int J Med Biosci

ISSN: 2663-2446 (Print) & Open Access DOI: 10.36344/ccijmb.2022.v04i02.002



Volume-4 | Issue-2 | May-Jun, 2022 |

**Case Report** 

# Diagnosis and Management of Cystic Lymphangioma of the Neck in the Newborn Hospital Fousseyni Daou De Kayes: About A Case

Mamaye Kouyate<sup>1\*</sup>

<sup>1</sup>Unité de chirurgie pédiatrique de l'hôpital Fousseyni Daou, Kayes, Mali

\*Corresponding author: Mamaye Kouyate

| **Received:** 18.04.2022 | **Accepted:** 21.05.2022 | **Published:** 27.05.2022 |

**Abstract:** Lymphangioma is a rare malformative benign tumor of the lyphantic vessels. It is a rare tumor and its cervico-facial location is more frequent [1, 6, 7, 12]. The clinical presentation is very polymorphic. The diagnosis is suspected by imaging and can only be confirmed by histological examination after surgery. We report a case referred from a community health center. Our objective is to determine the frequency of this pathology, but also to describe the diagnostic, therapeutic and evolutionary aspects in our hospital. This is a case that was taken in our service during 2021. **Keywords:** Cystic lymphangioma, vascular malformation, Kayes.

#### **INTRODUCTION**

Cystic lymphangiomas are rare benign dysembryoplasias of the lymphoganglion system, responsible for a tumor syndrome by angiolymphatic proliferation (figure 1). This condition, reported for the first time in 1828 by Radenbacher, is better known since the reference work carried out by Sabin in 1909 and 1912. Their location is mainly cervico-facial and their clinical revelation is generally very early [10]. The seriousness of these tumoral malformations in children is due, on the one hand, to their progressive potential likely to compress and invade the upper aerodigestive tract. After several studies on this pathology, certain methods of management have been decided: therapeutic abstention, surgical excision and sclerotherapy, except in cases of emergency [11].

### **OBSERVATION**

A newborn was referred to us for congenital swelling of the neck at 12 days of life figure(1). Born at 37 weeks of pregnancy, his mother had not undergone a prenatal consultation and gave birth vaginally, his birth weight was 3kg200 without any other particularities. On clinical examination, the child presented with a right cervico-dorsal swelling measuring 8cm in small diameter and 13cm in large diameter, which according to the parents was growing day by day. We had carried out a biological assessment which was normal with a hemoglobin level of 16g/dl. Ultrasound and cervico-thoracic CT scan all revealed cystic lymphangioma of

the neck. By transverse incision figure(2) we proceeded to a surgical intervention and removed en bloc the mass whose content was liquid figure[4] while sparing the vasculo-nervous bundle of the neck which is included between the sterno-cleido-mastoid muscle in before and the plane of the scalene muscles behind (figure: 3), after installation of a drain. This intervention occupied 0.30% of our interventions in 2021, which explains its rarity. The pathological examination of the surgical specimen led to the diagnosis of cystic lymphangioma of the neck. The postoperative course was simple, with no infection, right upper limb paralysis or dysphonia (figure: (5).

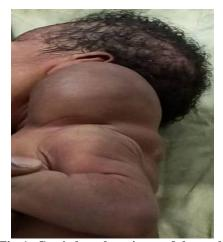

Fig-1: Cystic lymphangioma of the neck

Quick Response Code



**Journal homepage:** https://www.easpublisher.com/

Copyright © 2022 The Author(s): This is an open-access article distributed under the terms of the Creative Commons Attribution 4.0 International License (CC BY-NC 4.0) which permits unrestricted use, distribution, and reproduction in any medium for non-commercial use provided the original author and source are credited.

**Citation:** Mamaye Kouyate (2022). Diagnosis and Management of Cystic Lymphangioma of the Neck in the Newborn Hospital Fousseyni Daou De Kayes: About A Case. *Cross Current Int J Med Biosci*, 4(2), 11-13.

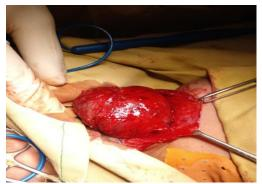

Fig-2: Transverse incision

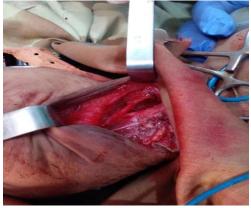

Fig-3: Removal of the cyst

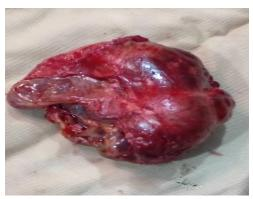

Fig-4: Cystic mass

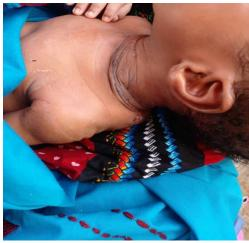

Fig-5: Healing

#### DISCUSSION

Cystic lymphangioma or hygroma cystica is a rare benign tumour. It can be located in several parts of the body (abdomen, thorax, pelvis, etc.): [3-5,10] but the cervico-facial location is more frequent in around 90% of cases before the age of 20, but can be discovered at any age due to evolutionary latency. Our case described is congenital with a rather remarkable increase in volume, causing psychosis in the parents. Some very rare localizations have been described in the literature: splenic, funicular, retroperitoneal localization [3, 6, 8, 9]. Two theories pathogenic are mentioned in the literature: the traumatic theory explains the occurrence of these cysts by an obstruction or a lymphatic contusion, but this theory is little disclosed by the clinical history and the congenital theory which is the most accepted as in our case. lymphangioma would come from a sequestration of embryonic lymphatic sac which would gradually fill with liquid [11]. The failure of the establishment of anastomosis between the normal and pathological vessels and the accumulation of lymphatic fluid would be responsible for the genesis of this lesion ref. The diagnosis is above all confirmed by the scanné and the anatomy pathology [12]. In our case the diagnosis was suspected from the physical examination, a translucent soft swelling as described in the rf literature. Ultrasound and CT scan. Surgery allowed us to elevate the tumor en bloc and confirm by histopathological examination.

# **CONCLUSION**

Cystic lymphangioma of the neck is congenital, for which the treatment of choice is currently surgery to avoid aperitif-digestive and aesthetic complications.

## REFERENCES

- Miloundja, J., Ngoma, A. M., Ella, R. M., Edzang, B. N., & N'Zouba, L. (2007, December). Lymphangiomes kystiques cervicofaciaux de l'enfant au Gabon. In *Annales d'Otolaryngologie et de Chirurgie Cervico-faciale* (Vol. 124, No. 6, pp. 277-284). Elsevier Masson.
- Perkins, J.A., Manning, S.C., Tempero, R.M., Cunningham, M.J., Edmonds, J.L., Hoffer, F.A. (2010). Malformations lymphatiques: bilan des traitements actuels. *Chirurgie du cou Otolaryngol.* juin 142(6); 795–803.
- 3. Ali, E., Karim, N., Hicham, A., & Mohamed, Z. (2016). Le lymphangiome kystique du plancher buccal étendu a la région sous mandibulaire de l'adulte. *The Pan African Medical Journal*, 24.
- 4. Balaji, R., Ramachandran, K. (2010). Lymphangiome kystique du sein : caractéristiques d'imagerie par résonance magnétique. *Breast Care* (*Bâle*) août; 5(4); 250–252.
- 5. Caron, P., & JL, R. (1979). Lymphangiomyomatose kystique thoracique et retroperitoneale. Interet de la lymphographie.

- 6. Okazaki, T., Iwatani, S., Yanai, T., Kobayashi, H., Kato, Y., Marusasa, T. (2007). Traitement du lymphangiome chez l'enfant : notre expérience de 128 cas. *J Pediatr Surg*, 42(2); 386–9.
- 7. Alqahtani, A., Nguyen, L.T., Flageole, H., Shaw, K., Laberge, J.M. (1999). 25 ans d'expérience dans les lymphangiomes chez l'enfant. *J Pediatr Surg*. Juillet, *34*(7); 1164–8.
- 8. Poyraz, A.S., Kilic, D., Hatipoglu, A., Ozulku, M., Sar, A., Bilezikci, B. (2004). Lymphangiome kystique confiné au médiastin chez un adulte. *Jpn J Thorac Chirurgie cardiovasculaire*. 2004 décembre; *52*(12); 567–9.
- 9. Perrot de M., Rostan, O., Morel, P., Le Coultre C. (1998). Lymphangiome abdominal chez l'adulte et l'enfant. *Br J Surg*. mars; 85(3); 395–7.

- 10. Saadi, A., Ayed, H., Karray, O., Kerkeni, W., Bouzouita, A., Cherif, M., ... & Chebil, M. (2016). Le lymphangiome kystique rétropéritonéal: à propos de 5 cas et revue de la littérature. *The Pan African Medical Journal*, 25.
- 11. Nadour, K., & Moujahid, M. (2016). Lymphangiome kystique cervico-thoracique: à propos d'un cas. *The Pan African Medical Journal*, 25.
- 12. Herbreteau, D., Enjolras, O., Lemarchand, F., Brette, M. D., Laurian, C., & Riche, M. C. (1992). Stratégie d'exploration des malformations vasculaires superficielles. *Journal des maladies vasculaires*, 17(1), 26-32.