# EAS Journal of Anaesthesiology and Critical Care

Abbreviated Key Title: EAS J Anesthesiol Crit Care ISSN: 2663-094X (Print) & 2663-676X (Online) Open Access Published By East African Scholars Publisher, Kenya



Volume-1 | Issue-1 | Jan-Feb-2019 |

### **Case Report**

# Case report Gas with cardiac arrest due to decompression illness

Ken-ichi Muramatsu MD.<sup>1</sup>, Hiroki Nagasawa MD.<sup>1</sup>, Youichi Yanagawa MD. PhD<sup>1</sup>

<sup>1</sup>Department of Acute Critical Care Medicine, Juntendo Shizuoka Hospital, Izunokuni City, Shizuoka Prefecture, Japan

\*Corresponding Author Youchi Yanagawa

**Abstract:** A 52-year-old male lost consciousness after 46 minutes of diving at a maximum depth 21 m. On arrival, he was in cardiac arrest. Advanced cardiac life support failed to obtain spontaneous circulation. Whole-body computed tomography (CT) immediately after ceasing resuscitation revealed multiple gas molecules in the thoracic wall, right ventricle, portal vein, inferior vena cava, descending aorta and spinal canal. We present a rare case of gas in the inferior vena cava, aorta or spinal canal after DCI. This unique case adds one more cause to the list of documented distribution of gas after DCI.

Keywords: cardiac arrest, spontaneous circulation, spinal canal.

## INTRODUCTION

Decompression illness (DCI) is caused by bubbles that appear in either the bloodstream or in other tissues in the body by ascending too fast from either underwater to the surface or from the surface to a high altitude (Torp KD et al, 2018). Postmortem computed tomography can easily demonstrate gas collections after diving accidents (Ozdoba C et al 2005). However, there has been no reports concerning gas in the inferior vena cava, aorta or spinal canal.

# CASE REPORT

A 52-year-old male lost consciousness after 46 minutes of diving at a maximum depth 21 m. On arrival, he was in cardiac arrest. Advanced cardiac life support failed to obtain spontaneous circulation. Whole-body computed tomography (CT) immediately after ceasing resuscitation revealed multiple gas molecules in the thoracic wall, right ventricle, portal vein, inferior vena cava, descending aorta and spinal canal (**Figure 1**).

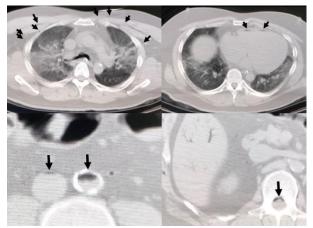

Figure 1: Whole-body computed tomography (CT) immediately after ceasing resuscitation.

The CT reveals multiple gas molecules in the thoracic wall, right ventricle, portal vein, inferior vena cava, descending aorta and spinal canal (arrow).

Gas in the inferior vena cava, aorta or spinal canal is rare even after DCI (Yanagawa Y et al, 2016, , Eroglu U et al, 2016). Postmortem putrefaction has been confirmed and putrefaction that occurred three hours postmortem in animal models using CT (Laurent PE, 2013). The present patient had been in a compressive situation and showed gas at one hour from collapse. The gases in the present case were diagnosed as having been induced by DCI.

Quick Response Code



Journal homepage: http://www.easpublisher.com/easjacc/ Article History Received: 19.01.2019 Accepted: 07.02.2019 Published: 18.02.2019 **Copyright © 2019 The Author(s):** This is an openaccess article distributed under the terms of the Creative Commons Attribution **4.0 International License (CC BY-NC 4.0)** which permits unrestricted use, distribution, and reproduction in any medium for non-commercial use provided the original author and source are credited.

DOI: 10.36349/easjacc.2019.v01i01.003

We present a rare case of gas in the inferior vena cava, aorta or spinal canal after DCI. This unique case adds one more cause to the list of documented distribution of gas after DCI.

#### Disclosure

Conflict of Interest: The all authors declare no conflicts of interest in association with this study.

# Acknowledgements

This manuscript received financial support from the Ministry of Education, Culture, Sports, Science and Technology (MEXT)-Supported Program for the Strategic Research Foundation at Private Universities, 2015-2019 concerning [The constitution of total researching system for comprehensive disaster, medical management, corresponding to wide-scale disaster].

# REFERENCES

- 1. Torp KD, Murphy-Lavoie HM (2018) Diving, Return To Diving StatPearls [Internet]. Treasure Island, Florida.
- 2. Ozdoba. C.(2005). Fatal scuba diving incident with massive gas embolism in cerebral and spinal arteries. Neuroradiology 7:411–6.
- 3. Yanagawa, Y. (2016).. The Migration of Air into the Aorta from a Pneumothorax in a Patient with a Penetrating Injury of the Aorta. Aorta (Stamford). 4:102-104.
- 4. Eroglu, U. (2016). Pneumorrhachis. Asian J Neurosurg. 11(2):172-3.
- 5. Laurent, P.E. (2013). Appearance of gas collections after scuba diving death: a computed tomography study in a porcine model. Int J Legal Med 127:177–184.