### **EAS Journal of Biotechnology and Genetics**

Abbreviated Key Title: EAS J Biotechnol Genet ISSN: 2663-189X (Print) & ISSN: 2663-7286 (Online) Published By East African Scholars Publisher, Kenya

Volume-7 | Issue-2 | Apr-Jun-2025 |

### **Original Research Article**

DOI: https://doi.org/10.36349/easjbg.2025.v07i02.003

OPEN ACCESS

# Appraisal of a New Histological Staining Method of *Helicobacter pylori* with Rubia cordifolia

Akash Singha Roy<sup>1</sup>, Sugat Sanyal<sup>2</sup>, Aakash Debnath<sup>1</sup>, Pooja Kumari<sup>1</sup>, Satadal Das<sup>3\*</sup>

<sup>1</sup>Department of Microbiology, Swami Vivekananda University, Barrackpore, West Bengal, India <sup>2</sup>Department of Pathology, Peerless Hospitax Hospital and Research Centre Limited, Kolkata, India

<sup>3</sup>Department of Microbiology and Molecular Biology, Peerless Hospitex Hospital and Research Centre Limited, Kolkata, India

Article History Received: 28.04.2025 Accepted: 02.06.2025 Published: 11.06.2025

Journal homepage: https://www.easpublisher.com



Abstract: Background: Among different histological staining methods for Helicobacter pylori, the Haematoxylin and Eosin (H&E) staining method is commonly used in most clinical laboratories. Rubia cordifolia, a herbaceous climber, commonly known as the Madder plant is well known for its colour which is commercially exploited in the textile industry. In this study, we explored whether this colouring agent can be utilized for staining H. pylori in histological sections. Methods: At first, we studied the nature and intensity of the Rubia root extract with different solvents and mordants. Then we observed that an excellent orange-yellow colour was developed when acetic acid was mixed with ethanol extract of the root powder. Results: A combined Haematoxylin and this extract not only stained H. pylori in an excellent way, but also revealed hidden bacteria in gastric pits and mucus very easily. *Conclusion*: A combined haemaxylin and Rubia (H&R) stain appear ideal for the demonstration of *H. pylori* in histological sections.

Keywords: Helicobacter pylori, Rubia cordifolia, Haematoxylin and Eosin staining.

Copyright © 2025 The Author(s): This is an open-access article distributed under the terms of the Creative Commons Attribution 4.0 International License (CC BY-NC 4.0) which permits unrestricted use, distribution, and reproduction in any medium for non-commercial use provided the original author and source are credited.

## INTRODUCTION

Helicobacter pylori is a gram-negative, spiralshaped bacterium discovered by Marshall and Warren in Australia in 1983. The microbe is well known to produce gastritis and ulcers. The Cag A toxin-producing strain is now well known as a class I bacterial carcinogen [1] causing gastric carcinoma and gastric mucosa-associated lymphoma. In India, by the adolescent period, about 80 percent population are exposed to the microorganism [2]. There are various methods for demonstration of H. pylori in the stomach biopsy samples – culture, H & E staining (haematoxylin and eosin), Gram stain, Giemsa stain, silver stain, immunohistochemistry and rapid urease test (RUT) [1, 9]. Considering the sensitivity, specificity, available infrastructure, cost, and laboratory personnel's choice, H & E staining appears best. Some other staining methods like Wright-Giemsa, thiazine, toluidine blue, and Alcian yellow are also not better than the H & E staining method.

The perennial herbaceous climber Rubia cordifolia commonly known as Madder has been used as an eco-friendly natural dye in the textile industry for a pretty long period. The colour of its root extract is due to

purpurin (CI-75410) and munjistin (CI-75370), both are anthraquinone derivative glucosides. Besides these two important colouring agents the root also contains small amounts of pseudo purpurin (CI-75420), xanthopurpurin (CI-75340), rubiadin, and nordamncanthal. Madder dye has been used from time immemorial and with different mordants the colouring potential has also been markedly improved. Indian madder is also used for its therapeutic qualities. Its roots are particularly important for its bioactive substances, including anthraquinones. The reddish-brown powdered roots of R. cordifolia have a fine, somewhat grainy texture, a bitter flavour, and an earthy smell [10].

The objective of this study is to observe whether R. cordifolia root extract can stain H. pylori in an optimum way in gastric biopsy tissue sections.

### **MATERIALS AND METHODS Collection of Samples**

Positive histopathological tissue slides containing H. pylori were obtained from the Histopathology Laboratory of a tertiary care hospital in Kolkata, India, following the Institutional Ethics Committee guidelines keeping the patients' identity anonymous. In this study, sections from the stored blocks of histologically diagnosed cases as chronic active gastritis with confirmed evidence of *H. Pylori* were considered. A positive result was considered when short, curved, or spiral bacilli were found on the epithelial surface, in the mucus layer, or in gastric pits.

### **Slide Preparation**

The slides were prepared in the histopathology lab using formalin-fixed, paraffin-embedded (FFPE) tissue sections.

### **Storage and Transportation**

The collected slides were stored at room temperature in slide boxes. They were transported to the research facility under controlled conditions to prevent damage.

### Collection of R. cordifolia Root Powder

*R. cordifolia* root powder was procured from a reputed century-old certified Ayurvedic medicine shop in Kolkata where most medicines are from plant origin. A qualified botanist of the shop identified the plant. The product was labeled as authentic and sourced from a reputed supplier adhering to Ayurvedic pharmacopoeial standards of India.

# Initial experiments for better stain extraction with different chemicals

Initial experiments were done with different chemicals (Table1) for better extraction and accentuation of the colour. In these experiments, we used 0.5mg root powder sample and 3 ml of chemical reagents in each case. After the addition of the chemicals, we observed the colour and their optical density (O.D.) at 530 nm. Details of the results are given in Table 1.

Table 1: Colour changes	of Rubia root no	wder extract with	different chemicals
Table 1. Colour changes	) of <b>Ku</b> bla 100t po	much chilact mith	uniter ent enemicais.

Reagents	Initial	Colour of the supernatant	Colour after 1h	Colour after 2 h
	colour	after centrifugation		
Alcohol (Ethanol or	Orange	Orange yellow	Orange yellow	Yellow
Methanol)	yellow			
Acetic acid	Prawn	Brownish red	Orange	Orange
(CH <sub>3</sub> COOH)	red			
20% Sulphuric acid	Orange	Brownish red	Brownish red	Brownish
$(H_2SO_4)$				Red
3% Hydrochloric acid	Orange	Orange yellow	Light orange	Light Orange
(HCl)	yellow			
Potassium ferricyanide	Light	Brick red	Brick red	Orange yellow
$(K_3[Fe (CN)_6])$	Grey			
1N Sodium hydroxide	Blackish	Blackish red	Blackish red	Blackish Red
(NaOH)	red			
10% KOH	Pink red	Pink red	Deep red	Grape red
Benedict solution	Violet	Deep green	Algae green	Deep green/
	red			Bluish Green
Fouchet's solution	Greenish	Greenish yellow	Greenish brown	Greenish black
	yellow	-		

In this study, we selected the ethanolic extract. Details of the preparation of this stain are given below.

### **Novel stain Preparation**

5 g of *R. cordifolia* root powder was weighed and mixed with 1 mL of ethanol in a clean Falcon tube. The suspension was mixed in the vortex and then heated in a water bath at 70–80°C for 15–20 minutes to facilitate the extraction of coloured anthraquinones, from the root powder into the solvent. After cooling to room temperature, 2 mL of glacial acetic acid was added to the mixture. The solution was stirred thoroughly to ensure uniform mixing. The prepared suspension was incubated at 37°C in an incubator for 24 hours to enhance the release of dye components and stabilize the staining solution. After that, the incubated mixture was centrifuged at 3000 rpm for 5 minutes, the supernatant was collected in a clean Falcon tube and stored at room temperature for subsequent use in staining procedures. Alcohol followed by acetic acid was used for extraction and mordanting. We observed absorbance in a UV spectrometer at 520 nm wavelength as the extracted colour of ethanol was orange-yellow and that of acetic acid orange. The absorbance with ethanol was 0.4921, while that with acetic acid was 1.0979.

#### **Staining procedure**

Besides the conventional H &E method, two other staining methods were used in this experiment.

#### Hematoxylin R. cordifolia (HR) stain method:

A dual staining method combining Harris hematoxylin for nuclear staining with the *R. cordifolia* root powder stain as a substitute for eosin. At first, deparaffinized *Helicobacter pylori* positive histological sections on slides were rehydrated through a graded ethanol series (absolute, 95%, 70%) for 10-15 minutes each and finally rinsed in distilled water for 2-3 minutes. After that, slides were immersed in Harris hematoxylin solution for 10-15 minutes. Next, excess hematoxylin was washed off under running tap water for 5 minutes. After that, the slides were immersed in the *R. cordifolia* stain for 5 minutes. Excess stain was removed by rinsing the slides in distilled water for 1-2 minutes. Finally, the stained slides were dried and mounted with a resin-based mounting medium DPX, and the stained slides were ready for microscopic examination.

# *R. cordifolia* stain method without Harris haematoxylin:

Only *R. cordifolia* stain was used for the entire staining. At first, deparaffinized *H.pylori* contained histopathological sections on slides that were rehydrated through a graded ethanol series (absolute, 95%, 70%) for 10-15 minutes each and rinsed in distilled water for 2-3 minutes. After that, the *R. cordifolia* stain was applied to the sections of the slides and incubated for 10-15

minutes. Excess stain was removed by rinsing the slides in distilled water for 1–2 minutes. The slides were dried and mounted using a resin-based mounting medium DPX, and finally were ready for microscopic examination.

## RESULTS

All *H pylori-positive* cases showed numerous *H. pylori*, particularly in the mucus layer and gastric pits.

The staining with Haematoxylin and Rubia showed excellent results revealing many *H. pylori* that were not visible with routine H&E stain. However, when stained with only Rubia, although some bacteria stained deeply after prolonged staining the staining is not as good as Haematoxylin and Rubia stain (Fig. 1 and Fig. 2). Thus this staining procedure appears ideal for histological staining of *H. pylori*.

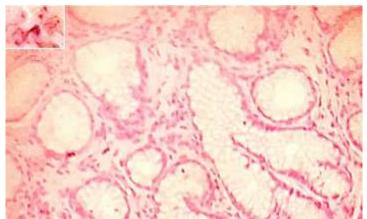

Fig. 1: Haematoxylin and Rubia (H&R) staining shows numerous *Helicobacter pylori* which are stained deeply in comparison to usual H&E staining and delineated clearly for easy diagnosis. Enlarged deeply stained bacteria are shown in the left upper box

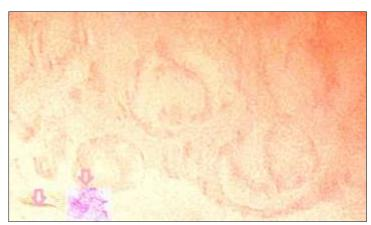

Fig. 2: Only Rubia staining without haematoxylin; although *H. pylori* are scattered throughout the microscopic field they are not prominent. Some deeply stained bacteria are shown after prolonged staining (arrow)

## **DISCUSSION**

Two new staining techniques were employed in this study, and each staining approach produces a different outcome. The staining procedure using hematoxylin for nuclear staining followed by Rubia root powder stain as a substitute for eosin produced distinct and satisfactory results on histopathological slides of *H. pylori*-infected tissue samples. The Rubia stain effectively highlighted the H. Pylori bacteria within the tissue samples when used with haematoxylin. The bacterial structures appeared as numerous small, curved, reddish-orange rods, surrounded by a reddish halo distinctly visible against the nuclei and the lightly stained tissue background. All H. pylori-positive cases showed numerous H. pylori particularly in the mucus layer and in the gastric pits. The combination of hematoxylin and Rubia stain provided excellent contrast between nuclei, cytoplasm, and bacterial structures. The staining method successfully preserved tissue morphology, allowing clear differentiation of infected areas. The result of this staining technique was most prominent and precise. Compared to synthetic stains, the Rubia stain offered a cost-effective, eco-friendly alternative with comparable diagnostic clarity.

pylori-positive Next, staining of Н. histopathological sections using Rubia root powder stain without haematoxylin yielded H. Pylori bacteria that were visible as small, curved rod-shaped structures within the tissue. The reddish-orange staining of the bacterial cells made them distinguishable from the surrounding tissue components. Minimal background staining was observed compared to Hematoxylin Rubia stain, ensuring a high-contrast appearance of stained bacterial structures only. However, the prepared stain does not offer diagnostic clarity comparable to conventional dyes.

It is important to demonstrate the presence of *H. pylori* in gastric biopsy because all positive cases are treated drastically with antibiotics and proton pump inhibitors [11,12]. Among different methods of detection of *H. pylori*, invasive techniques are more commonly used globally than noninvasive techniques. Important

noninvasive techniques are urea breath test, antigen assay in stool, and serum antibody assay. Facilities of some invasive techniques like culture, molecular testing, and immunohistochemistry are costly and available in only a few referral laboratories. Although many studies have indicated that for demonstration of H. pylori, H & E staining is as good as all other special stains [4, 13-15], our results indicated that replacing eosin of H& E stain with Rubia root extract showed better and excellent staining of H. pylori in the histological sections. The numerous H. pylori are not only visible in all the sections but they also become thick with a layering appearance for easy detection even by a non-experienced worker. In this study, we selected cases of chronic active gastritis because in these cases H. pylori are commonly found in histological sections. Our findings confirmed that regular H & R (Haematoxylin and Rubia) stained sections are much more effective for the detection of H. pylori in histological sections than the routine H & E staining and they can be easily identified in x400 magnification. Thus we assert that in all chronic gastritis cases, H & R staining can be performed easily with better results and even in sections with scant organisms this staining method will be an ideal one for all laboratories. The widespread use of proton pump inhibitors leads to a scant number of H. pylori in the sections [16]. These bacteria may be converted into coccoid and intracellular forms that may be missed in H&E staining. But with this new staining technique, they become thick and can be visualized easily. After staining with this method, the background is also clear. However, one must be careful with other bacteria and H. heilmannii, which may be present in the sections [17]. They usually remain in "clouds" and can be distinguished easily. H. heilmannii is elongated, corkscrew-like, and very thick compared to H. pylori.

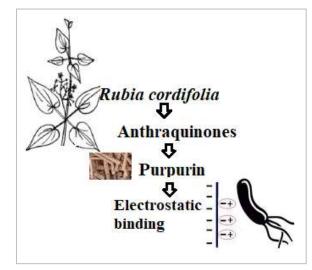

The method of staining by the powdered root extract of *R. cordifolia* is by binding its anthraquinones; with the lipids and proteins, which are present in host tissues and bacterial cell walls (Fig.3). Mainly purpurin of Rubia root extract makes a strong electrostatic binding

with Gram negative *H. pylori* cell wall. This approach is helpful in environments with limited resources when accessibility and cost are important factors.

## CONCLUSION

The study successfully demonstrated the efficacy of using Rubia root powder stain as a substitute for eosin in histopathological staining of *H. pylori*-infected tissue samples. The dual-staining method, which combined hematoxylin for nuclear staining and Rubia stain for cytoplasmic and bacterial visualization, provides excellent clarity and contrast.

### **Competing Interests**

There is no competing interest of any Author in this manuscript.

### Ethical approval

Hospital records without any identity of the patients was used in this study and anonymous sections were used as per Institutional Ethical Committee guidelines.

### **Author's Contribution**

SS and SD designed the study procedure, reviewed and edited the manuscript. ASR and others carried out the experiment, analysed the results and wrote the manuscript.

### **Funding Source**

This study was not supported by any funding.

### Acknowledgements

The Authors acknowledge the support given by the Managing Director of Peerless Hospitex Hospital and Research Centre Limited for this study. The Authors also acknowledge the assistance of laboratory works given by Arup Kumar Dawn.

## REFERENCES

- 1. Simor AE, cooter NB, Low DE. Comparison of four stains and a urease test for rapid detection of Helicobacter pylori in gastric biopsies. Eur J Clin Microbiol Infect Dis 1990;9:350-2.
- 2. Munoz E, Corcuera MT, Roldan M, Gomez F, *et al.* Comparative study of microbiological and histopathological techniques used for the detection of Helicobacter pylori. Eur J Histochem 1998;42:297-302.
- Ricci C, Holton J, Vaira D. Diagnosis of Helicobacter pylori: invasive and non-invasive tests. Best Pract Res Clin Gastroenterol 2007;21:293-313.
- 4. Anim JT, Al-Sobkie N, Prasad A, John B, *et al.* Assessment of different methods for staining Helicobacter pylori in endoscopic gastric biopsies. Acta Histochem 2000;102:129-37.

- El-Zimaity HM, Segura AM, Genta RM, Graham DY. Histologic assessment of Helicobacter pylori status after therapy: comparison of Giemsa, Diff-Quik, and Genta stains. Mod Pathol 1998;11:288-91.
- 6. Onders RP. Detection methods of Helicobacter pylori: accuracy and costs. Am Surg 1997;63:665-8.
- Hartman DJ, Owens SR. Are routine ancillary stains required to diagnose Helicobacter infection in gastric biopsy specimens? An institutional quality assurance review. Am J Clin Pathol. 2012; 137:255– 260.
- Wang XI, Zhang S, Abreo F, *et al.* The role of routine immunohistochemistry for Helicobacter pylori in gastric biopsy. Ann Diagn Pathol. 2010;14:256–259.
- 9. Wright CL, Kelly JK. The use of routine special stains for upper gastrointestinal biopsies. Am J Surg Pathol. 2006;30:357–361.
- Wen M, Chen Q, Chen W, Yang J, Zhou X, Zhang C, Wu A, Lai J, Chen J, Mei Q, Yang S, Lan C, Wu J, Huang F, Wang L. A comprehensive review of *Rubia cordifolia* L.: Traditional uses, phytochemistry, pharmacological activities, and clinical applications. Front Pharmacol. 2022;13:965390.
- 11. Peura D. Helicobacter pylori: rational management options. Am J Med 1998;105:424-30.
- 12. Graham DY, Rakel RE, Fendrick AM, et al. Practical advice on eradicating Helicobacter pylori infections. Postgrad Med 1999;105: 137-40.
- Jhala N, Lechago S, Lechago J, Younes M. Is immunostaining for Helicobacter pylori superior to the special stain thiazine in detecting small numbers of H. pylori in gastric biopsies? Appl Immunohistochem Mol Morphol 2002;10:82-4.
- Loffeld RJ, Stobberingh E, Flendrig JA, *et al.* Helicobacter pylori in gastric biopsy speciments. Comparison of culture, modified Giemsa stain, and immunohistochemistry. A retrospective study. J Pathol 1991;165:69-73.
- Toulaymat M, Macroni S, Garb J, et al. Endoscopic biopsy pathology of Helicobacter pylori gastritic. Comparision of bacterial detection by immunohistochemistry and Genta stain. Arch Pathol Laboratory Med 1999;123:778-81.
- Nasser SC, Slim M, Nassif JG, Nasser SM. Influence of proton pump inhibitors on gastritis diagnosis and pathologic gastric changes. World J Gastroenterol. 2015;21(15):4599-606.
- 17. Geng, C. *et al. Helicobacter heilmannii* Infection: Dog-Derived Dyspepsia?The American Journal of Medicine,2021, 134:10, e518 - e519.

**Cite This Article:** Akash Singh Roy, Sugat Sanyal, Aakash Debnath, Pooja Kumari, Satadal Das (2025). Appraisal of a new histological staining method of *Helicobacter pylori* with *Rubia cordifolia*. *EAS J Biotechnol Genet*, 7(2), 34-38.