EAS Journal of Orthopaedic and Physiotherapy

Abbreviated Key Title: EAS J Orthop Physiother ISSN: 2663-0974 (Print) & ISSN: 2663-8320 (Online) Published By East African Scholars Publisher, Kenya

Volume-1 | Issue-5 | Sept-Oct-2019 |



Research Article

Esmarch Bandage as a Reduction Tool for Closed Reduction Pinning In Pediatric Supracondylar Humerus Fractures

Dr.Anil Gowtham Manivannan¹, Dr.K.Shanmugasundaram² and Dr.A.P.Sreenath³

- ¹ Consultant Orthopedic Surgeon, Tamil Nadu, India
- ² Chief Consultant Orthopedic Surgeon, Tamil Nadu, India
- ³Consultant Trauma & Arthroplasty Surgeon, Arathana Hospital, 120, Coimbatore main road, Pollachi, Tamil Nadu, India

*Corresponding Author Dr.Anil Gowtham Maniyannan

Abstract: In the pediatric population, distal humerus fractures account for nearly 12% of all elbow fractures often presents as emergency with vascular and neurological complications. Our technique in the operative management of supracondylar fractures uses the external application of an Esmarch bandage as a reduction tool followed by K-wire fixation under fluroscopy. This technique decreases the need for soft-tissue release and, therefore maintains soft-tissue vascularity of the small fracture fragments. This relatively simple operative technique makes for a more seamless operative process, improved reduction, and key preservation of soft-tissue vascularity.

Keywords: Supracondylar humerus, Esmarch bandage, reduction tool.

INTRODUCTION:

Closed reduction and percutaneous pin fixation is the recommended treatment of displaced (Gartland types II and III) supracondylar humerus fractures. The surgical treatment for supracondylar fractures of the humerus in children has dramatically lowered the rate of complications from this injury. Medial communition is a subtle finding that, if treated nonoperatively, is likely to lead to unacceptable varus malunion. The incidence rates of malunion (cubitus varus) and compartment syndrome have both decreased. Nerve injury accompanying this type of fracture (prevalence, 5% to 19%) is usually a neurapraxia, which should be managed conservatively. Vascular insufficiency at presentation (prevalence, 5% to 17%) should be managed initially by rapid closed reduction and pinning without arteriography. Persistent vascular insufficiency necessitates exploration and vascular reconstruction. The purpose of this study was to develop a model of supracondylar humerus fractures fixation using esmarch bandage intraoperatively as a reduction tool.

MATERIALS AND METHODS:

Our technique involves the use of a bandage that is universally available in orthopedic operating rooms. After anesthesia, the fracture is reduced under fluoroscopy guidance and esmarch bandage is applied to withhold the reduction. It is easy to apply by the principal surgeon. Thus eliminating the need for an assisting surgeon/ technical scrub person during the surgery. Followed which the reduction is stabilized with two or three 'K' wires randomly. 25 closed pediatric distal humerus fractures that had undergone surgery between August 2016 and June 2018 with the above mentioned technique were included in the study. Observational tools were recorded such as operating time, number of surgical scrub staff involved, radiation exposure under fluoroscopy and post-op monitoring of compartment syndrome. The need for a medial pin for maximal stability remains controversial. Here, we have randomly used unilateral and bilateral pins for fixation. This suggested technique decreases the need for softtissue release and, therefore maintains soft-tissue vascularityof the small fracture fragments and reduces the need for assisting surgeon.

Quick Response Code



Journal homepage:

http://www.easpublisher.com/easjop/

Article History

Received: 22.08.2019 Accepted: 07.09.2019 Published: 14.09.2019 Copyright © 2019 The Author(s): This is an openaccess article distributed under the terms of the Creative Commons Attribution 4.0 International License (CC BY-NC 4.0) which permits unrestricted use, distribution, and reproduction in any medium for non-commercial use provided the original author and source are credited.

DOI: 10.36349/easjop.2019.v01i05.001

CASE CAPSULE:

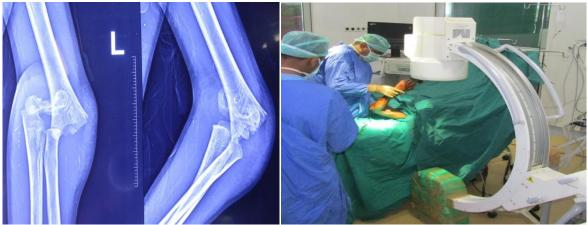

Pre-operative radiograph

closed reduction under fluoroscopy

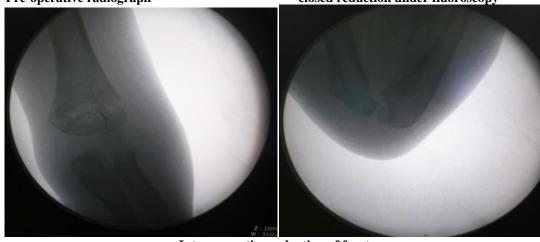

Intra-operative reduction of fracture

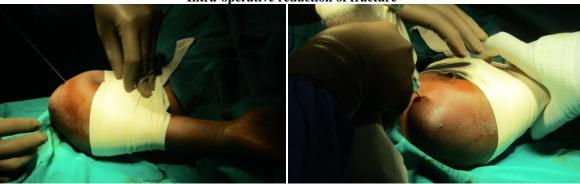

Esmarch bandage as a reduction tool

Stabilization with K wires

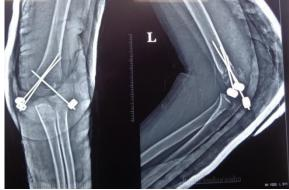

Post-operative radiograph

RESULTS:

The study population n=25 consists of 18 boys and 7 girls. The mean age distribution was 7.36 years. The side of elbow fractures was predominantly left -18 and right -7. The fractures were classified according to Gartland classification. Type II fracture constitutes for 20 children and Type III constitutes for 5 children. The choice on unilateral versus bilateral pinning was random as the surgeon decides intra-operatively. Two pins lateral versus bilateral was used to fix 20 fractures and rest 5 was three pins fixation. Most of the type III unstable fractures required bilateral pinning with 3 pins intra-operatively. On follow up, there was no difference observed between bilateral and unilateral pinning in supracondylar humerus fractures in terms of stability. The mean operating time was less than 15 minutes with a mean of 13.26. There was no immediate post-operative complication observed in the above cases.

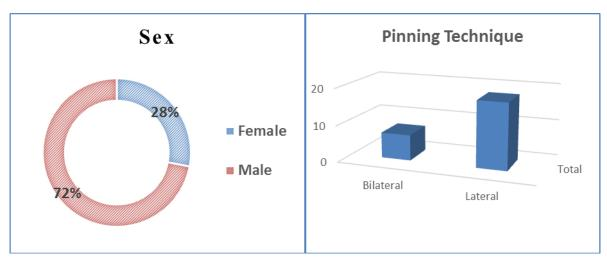

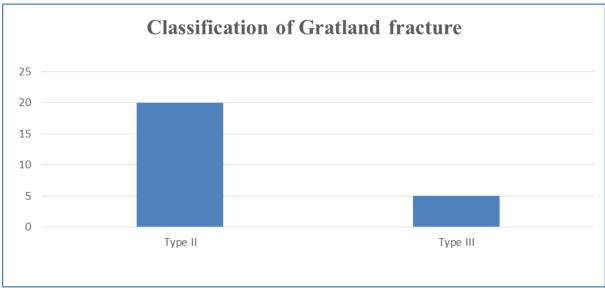

DISCUSSION:

Supracondylar fracture of the humerus is one of the most common encountered injury after clavicle and both bone forearm fracture in pediatric age group with a male predominance (as compared to our study) accounting for 16% of all pediatric fractures and 60% of all pediatric elbow fractures, classically occurring as a result of fall on an outstretched hand. The non-dominant arm was more often injured. Falls from a height accounted for 70% of the fractures. Children \leq 3 years old tended to fall off of household objects (beds, couches, other objects 3-6 feet high), and children 4 years and older tended to fall from playground equipment such as monkey bars, slides, and swings.

Safety precautions should be implemented in homes of young children and at playgrounds to avoid these fractures.

Percutaneous fixation is popular, and was described by Judet and Swenson as an osteosynthesis technique based on the work by Miller (1939) which recommends this method for the surgical treatment, its widespread use is due to a series of advantages, including low cost, safety, efficiency and minimal hospitalization times. External application of the Esmarch bandage decreases the need for soft-tissue release and, therefore, theoretically, maintains soft-tissue vascularity of the small fracture fragments. The

use of the bandage, which can be tied to itself after each turn of compression, minimizes the effort on the surgical assistant or resident, the assistant no longer needs to hold the wrist, forearm, and elbow position while attempting to retract in the surgical wound during reduction. In this manner, a more controlled and constant soft tissue tension can be applied, with focus turned to the fracture reduction and protection of vital neuro vascular structures. It minimizes the risk of redisplacement of fracture fragments with repeated manipulations when holding the reduction manually by assistant. It has been suggested that the ratio of elbow growth to width has the same biomechanical importance as longitudinal growth in terms of muscle balance and stability. We agree with the concept that Kwire fixation should be used in the very young. However, the type of fixation should be modified depending on age. In our own experience, more than 75% of these injuries have occurred in pediatrics. In younger patients, K-wire fixation may be used due to decreased physiologic stresses than implants.

Sibinski *et al.*, confirmed that uncomplicated, displaced supracondylar fractures do not have to be treated at emergency. A delay to operation of more than 12 hours did not increase the hospital stay, the length of the operation or the incidence of open reduction. The number of peri-operative complications was low and the final outcome unaffected by the timing of treatment. Woratanara et al. stated that lateral pinning is preferable to cross pinning for fixation of pediatric supracondylar humerus fractures as a result of decreased risk of ulnar nerve injury. Though, in our cases with random bilateral pinning we had no nerve injuries. The operating scrub personnel were only two in our study; less theater trafficking and we had no post op infection.

CONCLUSION:

Our technique involves the use of a bandage that is available in orthopedic operating rooms. It is easy to apply by either the principal or assisting surgeon. With practice, it cuts down operative time and can help substitute for an assistant. This relatively simple operative technique makes a more feasible operative process, improved reduction and key preservation of soft-tissue vascularity.

REFERENCES:

- Supracondylar Fractures of the Humerus in Children Otsuka, Norman Y. MD; Kasser, James R. MD JAAOS - Journal of the American Academy of Orthopaedic Surgeons: January-February 1997 -Volume 5 - Issue 1 - p 19–26.
- Etiology of Supracondylar Humerus Fractures Farnsworth, Christine; Silva, Patricia; Mubarak, Scott Journal of Pediatric Orthopaedics: January-February 1998 - Volume 18 - Issue 1 - p 38-42Trauma
- 3. Open reduction of medial epicondyle fractures:operative tips for technical ease Atul F.

- Kamath Æ Stephanie R. Harish S. Hosalkar. J Child Orthop (2009) 3:331–336. DOI 10.1007/s11832-009-0185-6.
- 4. Delay increases the need for open reduction of type-III supracondylar fractures of the humerus. J Bone Joint Surg [Br] 2006;88-B:528-30.
- 5. Early versus delayed treatment of extensiontype-3 supracondylar fractures of the humerus in children. J Bone Joint Surg [Br] 2006;88-B:380-1.
- 6. Supracondylar humeral fractures in children. Ten years' experience in a teaching hospital. J Bone Joint Surg [Br] 2006;88-B:362-5.
- 7. Supracondylar fracture of the humerus in children: fixation with two crossed kirschner wires. Roni azevedocarvalho, nelson francofilho. SBOT. Doi.org/10.1016/s2255-4971 (15)30025-2.